Copen Access Full Text Article

# Moringa seeds mitigate oxidative stress and promote antioxidant activity in aging male rats

Noha Sayed Hamed<sup>\*®</sup>, Hoda Badr Hammad, Mona Ibrahim Abdou

### ABSTRACT

Introduction: The aim of this study was to examine the antioxidant effects of one of the natural plant sources against oxidative stress caused by aging. Moringa oleifera seeds (MOS), the less utilized part, were chosen to investigate their role against oxidative stress in aging male albino rats. Methods: DPPH (2,2-diphenyl-1-picryl-hydrazyl-hydrate), ABTS (2,2'-azino-bis (3-ethylbenzothiazoline-6sulfonic acid)), polyphenols, some vitamins, and amino acids were estimated in the moringa seeds. The animals were mainly divided into two groups: adult and elderly rats. Each group was further subdivided equally into normal (not treated) and treated rats (which were orally administered an aqueous ground suspension of the MOS seeds) at a dose of 500 mg/kg body weight for four weeks (five days/week). Serum levels of free testosterone, free triiodothyronine (FT3), free thyroxine (FT4), and liver and kidney function were assessed. Additionally, histopathological investigations of brain and testicular tissue samples were conducted. Glutathione S-transferase (GST), malondialdehyde (MDA), and acetylcholinesterase (AChE) were measured in the homogenates of brain and testicular tissues. Results: The results reveal a powerful antioxidant effect of MOS, indicated by a significant reduction in MDA levels along with a significant increase in GST and AChE concentrations. MOS treatment significantly increased serum testosterone levels and thyroid hormone levels in the male rats' serum. Conclusion: MOS could improve most oxidative stress disorders associated with aging in male rats. Finally, the inadequacy of research on brain and testicular aging has been identified, and new research options have been proposed to aid in the treatment of brain and testicular aging. Further study in this area may uncover the underlying mechanisms, paving the way for the development of new treatments for age-related issues.

Key words: Moringa oleifera seed, aging, oxidative stress, brain, testicular tissues, testosterone

### **INTRODUCTION**

Radioisotopes Department, Nuclear Research Centre, Egyptian Atomic Energy Authority, Cairo 11787, Egypt

### Correspondence

Noha Sayed Hamed, Radioisotopes Department, Nuclear Research Centre, Egyptian Atomic Energy Authority, Cairo 11787, Egypt

Email: noha.sayed@eaea.org.eg

### History

- Received: Jul 10, 2024
- Accepted: Sep 26, 2024
- Published Online: Oct 31, 2024

### DOI :10.15419/bmrat.v11i10.926



### Copyright

© Biomedpress. This is an openaccess article distributed under the terms of the Creative Commons Attribution 4.0 International license.



loss of several body functions<sup>1</sup>. As age progresses, the brain undergoes biological, psychosocial, neuroanatomical, and neurophysiological changes that are all associated with a decline in cognitive function<sup>2</sup>. There is accumulating evidence that increasing male age has a considerable detrimental influence on spermatogenesis and fertilization<sup>3</sup>. The spermatogenesis microenvironment reveals major anomalies with age, such as reduced number, organelle aging, aberrant hormone production, and deficiencies of the blood-testicular barrier<sup>4</sup>. Aging is characterized by a gradual decrease in tissue and organ function. According to the oxidative stress theory of aging, the accumulation of harmful reactive oxygen and nitrogen free radicals leads to age-related functional impairments. In addition, oxidative stress contributes to a number of age-related illnesses, such as sarcopenia and frailty (e.g., cardiovascular diseases, obstructive pulmonary disease, diabetes, renal disease, neu-

The aging process is defined as a gradual, unavoidable

rodegenerative diseases, and cancer). Antioxidant defenses mitigate the detrimental effects of free radicals, which are produced by a range of internal and environmental processes. Oxidative stress is brought on by an imbalance between the production of free radicals and antioxidant defenses<sup>5</sup>. Phytochemical prevention of serious health conditions has gained global recognition, with studies on the anti-aging properties of plant extracts garnering substantial attention.

*Moringa oleifera* (MO) is a medicinal plant belonging to the family Moringaceae. The MOS has recently drawn a lot of interest because of its nutritional value and health advantages<sup>6</sup>. MOS (fresh, powdered, or cooked) includes a wide range of nutrients, such as significant sulfur amino acids, protein, and minerals<sup>7</sup>. Recently, bioactive peptides generated from natural plants have gained attention in the health and pharmaceutical industries<sup>8</sup>. According to Jain *et al.*<sup>9</sup>, MOS contains around 52% of all necessary amino acids, making it a possible source of functional protein isolate. Because of the harmonized amino acid content, MOS protein could be utilized instead of

**Cite this article :** Hamed N S, Hammad H B, Abdou M I. **Moringa seeds mitigate oxidative stress and promote antioxidant activity in aging male rats**. *Biomed. Res. Ther.* 2024; 11(10):6813-6824.

other sources of protein for human diets. MOS protein contains significant levels of cysteine and methionine (43.6 g/kg protein), which are comparable to chicken eggs, cow, and human milk<sup>10</sup>. MOS has displayed a plethora of bioactivities such as antioxidant<sup>11</sup>, anti-inflammatory<sup>12</sup>, antimicrobial<sup>13</sup>, antiviral<sup>14</sup>, liver-protective<sup>15</sup>, anti-diabetic<sup>16</sup>, antitumor<sup>17</sup>, and cardio-protective activities<sup>18</sup>.

Previous research has concentrated on the utilization of MOS and its protective mechanisms in various tissues rather than the brain. As a result, the current study employs MOS to assess its effect as an antioxidant against oxidative stress produced by aging, such as serum biochemical disturbance and brain and testicular tissue damage.

### **METHODS**

All materials were of analytical grade and were purchased from commercial stores.

### **Determination of DPPH**

The free radical scavenging capacity of MOS was determined using the stable DPPH (2,2-diphenyl-1-picryl-hydrazyl-hydrate), according to Hwang and Do Thi<sup>19</sup>.

### Radical ABTS Scavenging Activity Determination

ABTS (2,2'-azino-bis (3-ethylbenzothiazoline-6-sulfonic acid)) stock solutions were produced according to Hwang and Do Thi<sup>19</sup>.

### High-Performance Liquid Chromatography (HPLC)

The phytochemical, amino acids, and vitamin B composition of MOS were analyzed using HPLC. Fifty milligrams of MOS was combined with 5 mL of H<sub>2</sub>O and 5 mL of HCl, heated at 100°C for 24 hours, and filtered. Finally, 1 mL of filtrate was dried, resuspended in 0.1 M HCl, and injected into the HPLC. HPLC analysis was performed using an Agilent 1260 series. The Eclipse C18 column (4.6 mm x 250 mm i.d., 5  $\mu$ m) temperature was maintained at 40°C.

### Preparation of MOS and Experimental Animal Groups

Dry Moringa oleifera seeds (MOS) were purchased from the laboratories of the National Research Centre, Giza, Egypt. MOS were washed and peeled. A mortar was used to grind and finely powder the seeds, which were then used as a suspension in distilled water. Twenty male Wistar albino rats were obtained from the animal house of the Nuclear Research Centre, Egyptian Atomic Energy Authority (EAEA). Before beginning the experiment, rats were kept in the Animal House of the Nuclear Research Centre's Radioisotopes Department for two weeks.

Rats were divided into four groups (five animals each): **G1**: five normal adult rats (2 months) without any treatment. **G2**: five normal adult rats (2 months) received orally 500 mg/Kg b.wt MOS (in a gradual increase of the dose from 100-500 mg/Kg b.wt during the first week) for 4 weeks (five days/week) according to El-Hak *et al.*<sup>20</sup>, with some modification. **G3**: five aged (14 months) male rats without any treatment. **G4**: five aged (14 months) male rats received orally 500 mg/Kg b.wt MOS as in G2.

### **Sample Collection**

Twenty-four hours after the last administration of MOS, we anesthetized the rats and humanely decapitated them to collect samples. Blood samples were collected without anticoagulants and centrifuged for five minutes at 3000 rpm to separate the serum. The rats' brain and testicular tissues from each group were subsequently collected.

### Liver and Kidney Function

Serum alanine aminotransferase (ALT), aspartate aminotransferase (AST) enzymes, albumin, urea, and serum creatinine were determined using assay kits obtained from Vitro Scient Co. (Cairo, Egypt).

# Thyroid and Testosterone Determination by Radioimmunoassay

Serum FT3 (Cat. No. A13430), FT4 (Cat. No. 33880), and free testosterone (Cat. No. DSL4900) were determined using a commercial kit purchased from Beckman Coulter, Immunotech, Czech Republic.

### Brain and Testicular Tissue Homogenate Preparation

The brain and testicular tissues of the rats in each group (10% wt/v) were promptly homogenized using a German IKA homogenizer. The tissue was cleansed with ice-cold PBS (0.01M, pH 7.4). Then, the homogenates were centrifuged at 5000 rpm for 15 minutes at  $4^{\circ}$ C with a Beckman Coulter Allegra 64R fixed-angle rotor (PN 392050).

### Antioxidant Detection

Acetylcholine Esterase (AChE): AChE activity was measured according to Ellman *et al.*<sup>21</sup>.

Glutathione S-transferase (GST) Kinetic Assays: GST activities towards 1-chloro-2,4-dinitrobenzene (CDNB) were measured spectrophotometrically at 340 nm according to Habig *et al.*<sup>22</sup>.

Lipid Peroxidation: Lipid peroxidation (LPO) was assessed in terms of malondialdehyde (MDA) creation, according to the assay stated by Ohkawa *et al.*<sup>23</sup>. The MDA concentration was quantified as nmol MDA/mg protein.

### **Histopathological Examination**

The brain and testicular tissue samples were collected in various groups and well-preserved in 10% formalin saline for one day. After washing with tap water, dehydration was accomplished using successive dilutions of alcohol (methyl, ethyl, and absolute ethyl). Specimens were cleaned in xylene and fixed in paraffin at 56°C in a hot air oven for one day according to Banchroft *et al.*<sup>24</sup>.

### **Statistical Analysis**

Results are represented as mean values  $\pm$  standard error. A parametric test was used to determine whether the data had a normal distribution, and thereafter, various assessments were statistically analyzed using one-way ANOVA tests, followed by Tukey's HSD multiple comparisons as a post-hoc test, to identify the significant differences between the various groups. A p-value of < 0.05 was considered statistically significant. The software SPSS statistical version 20 (SPSS\* Inc., USA) was used for all statistical evaluations.

### RESULTS

### **DPPH and ABTS**

The *in vitro* results indicated that DPPH scavenging activity had a value of 0.395 mg trolox/g, and the radical scavenging activities of ABTS were 0.802 mg trolox/g.

### HPLC

The phytochemical, amino acids, and vitamin B of MOS were estimated using HPLC. The individual phenolic and flavonoid compounds results showed that chlorogenic acid and kaempferol had a strong response and more intense peaks (**Table 1** and **Figure 1**). The vitamin B content in MOS was estimated using HPLC. The results showed that vitamins B6 (2693.42  $\mu$ g/g) and B12 (1577.69  $\mu$ g/g) had the highest concentration, as shown in **Table 2** and **Figure 2**. The amino acid content in MOS is shown in **Table 3** and **Figure 3**.

### *In vivo* results

### **Toxicity test of MOS**

Acute oral administration of MOS up to 500 mg/kg resulted in no adverse effects in the experimental animals, including food intake, atypical body growth, decreased activity, diarrhea, bleeding, or mortality. As a result, no fatal dosage was established in this study.

### Liver and kidney function

The results indicated that aging induced moderate changes in the biochemical parameters and an imbalance of oxidants and antioxidants in the male rats. There was a significant increase in serum urea, ALT, and AST levels in the aged rats compared to the control group. Treatment of rats with MOS significantly (P < 0.05) reduced urea levels in the serum of aged rats (**Table 4**). Furthermore, data showed that ALT, creatinine, and albumin levels were lower in MOS-treated rats than in control adult rats.

# Effect of the MOS on testosterone and thyroid hormones

Aging showed a significant decrease in FT3, FT4, and free testosterone (**Table 4**). MOS treatment significantly increased serum testosterone levels and thyroid hormones in male rats.

### Effect of the MOS on oxidative status

The results indicated that aging induced an imbalance of oxidants and antioxidants in male rats. Aging showed a significant increase in lipid peroxidation in testicular and brain tissues (**Table 5**). Treatment of rats with MOS significantly (P < 0.05) diminished the raised values of MDA in the aged group (**Table 5**). The abnormally declined activities of GST and AChE enzymes significantly increased in the old group administered MOS when compared with control. The administration of MOS dramatically increased GST and AChE levels compared to untreated rats.

### Histopathological findings

The histopathological investigation of the testicular and brain tissue of different groups is provided in **Figure 4** and **Figure 5**, respectively. Table 6 illustrates the histopathological changes in the testes and brains of rats administered moringa or not, based on the scoring severity of injury.

### DISCUSSION

The worldwide issue of population aging is becoming increasingly problematic as the global economy and medical care expand. Age-related disorders are

MOS (1g/15 ml)							
Compounds	Area	Concentration (µg/ml)	Concentration (µg/g)				
Gallic acid	30.83	2.43	36.46				
Chlorogenic acid	28.42	4.30	64.52				
Catechin	1.49	0.35	5.28				
Coffeic acid	2.66	0.20	2.93				
Syringic acid	2.17	0.19	2.78				
Pyro catechol	16.38	2.38	35.69				
Vanillin	41.11	1.42	21.32				
Cinnamic acid	42.52	0.85	12.71				
Kaempferol	18.02	2.82	42.36				

Table 1: Individual phenolic and flavonoid compounds of moringa oleifera seed (MOS)

Table 2: The vitamin B content in Moringa
oleifera seed (MOS)

MOS (1g/15 ml)							
Area Concentration ( $\mu$ g/g)							
Vitamin B1	11.65	437.14					
Vitamin B2	5.37	76.50					
Vitamin B6	35.15	2693.42					
Vitamin B9	3.40	244.52					
Vitamin B12	12.60	1577.69					

affecting an increasing number of senior individuals<sup>25</sup>. Consequently, the demand for natural plantbased treatments that prevent and treat age-related illnesses is growing. This study employs MOS to assess its effects as an antioxidant and anti-aging agent against oxidative stress caused by aging, such as brain and testicular damage.

The phytochemical composition, vitamin B content, and amino acids of MOS used in this study are presented in **Tables 1 and 2** and **Table 3**. MOS has been shown to contain bioactive secondary metabolites such as flavonoids (catechin, kaempferol, vanillin), with the most abundant being kaempferol (42.36  $\mu$ g/g), and phenolic acids (ellagic acid, gallic acid, ferulic acid, chlorogenic acid), with the most abundant being chlorogenic acid (64.52  $\mu$ g/g). Manisha *et al.*<sup>26</sup> demonstrated that MO leaves contained flavonoids, mainly quercetin and kaempferol, with concentrations of up to 137.81 and 106.75 mg/g, respectively, and phenolic acids, which include ferulic acid, ellagic acid, and chlorogenic acid.

Infertility affects 50-80 million people worldwide, with males accounting for 20-50% of cases<sup>27</sup>. In the

present study, the effect of MOS in enhancing male reproduction is clearly observed in the aged group compared to the control. The antioxidants in MOS worked in tandem with the epididymis's antioxidant system to further protect and improve the process of spermatogenesis. Aging may be associated with a rise in endogenous ROS, which reduces antioxidant enzyme activity, with Leydig cells being particularly vulnerable to this impact. High ROS levels can alter the hormonal balance that governs male reproductive processes by acting on the hypothalamic-pituitarygonadotropic (HPG) axis<sup>28</sup>. Reduced LH secretion causes Leydig cells to generate insufficient testosterone<sup>29</sup>, resulting in uncontrolled spermatogenesis and suppression of sexual behavior<sup>30</sup>. In spermatozoa, MDA molecules enter the cell membrane structure, disrupting the symmetric distribution of lipid membrane components. Lipid peroxidation destroys the central region of the sperm cell, resulting in a loss of acrosome ability for fertilization<sup>31</sup>. Moringa leaves might have beneficial effects on improving male sexual performance in stress-induced sexual dysfunction in rats<sup>32</sup>. Zade et al.<sup>33</sup> investigated the effects of

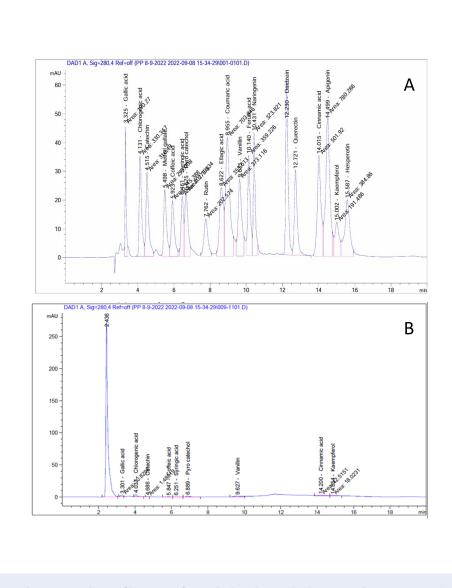

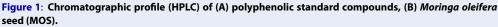

the aqueous seed extract on the frequency of mounting and intromission in male rats. The investigators concluded that MOS may improve male sexual behavior because it also significantly boosts desire and sperm count. MO has been used to treat male sexual functions such as desire, erectile dysfunction, and testicular damage<sup>34</sup>. After oral administration of MO, aged rats (18-19 months old) showed improvements in sperm count and morphology, indicating its potential utility in the treatment of sperm abnormalities<sup>35</sup>. Furthermore, MO is a preventative approach for a variety of ailments and disorders, such as testosteroneinduced benign prostatic hyperplasia<sup>36</sup>.

This study provides findings on the role of MOS on brain cholinergic enzyme (AChE) and MDA. The G2 and G4 groups (MOS administration) presented a significant drop in MDA level and an increase in GST and AChE activities when compared to control groups. MOS contains high phenol and flavonoid content, which are crucial oxidative components in plants. Their antioxidant activity is attributed to their redox characteristics, which help scavenge and neutralize free radicals. MO is utilized to treat neurodegenerative illnesses, including Alzheimer's, ischemic

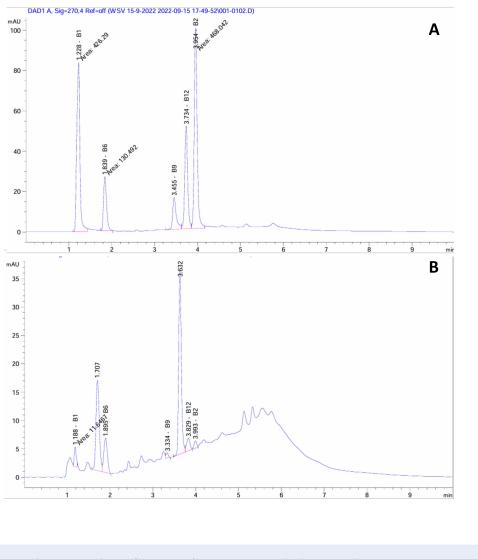

Figure 2: Chromatographic profile (HPLC) of (A) vitamin B standard compounds, (B) vitamin B content in *moringa oleifera* seed (MOS).

stroke, and epilepsy<sup>37</sup>. Aging of the brain can cause memory and cognitive impairment, which is commonly associated with changes in the structural flexibility of dendritic spines. In elderly animals and humans, spine number and maturity are reduced, along with alterations in synaptic transmission, which may represent abnormal neuronal plasticity intimately related to reduced brain function. In the most severe cases, a neurodegenerative illness that entirely destroys the basic processes of brain development is possible <sup>38</sup>.

This study concluded that MOS improves the role of the thyroid by raising thyroid hormones (FT3 and FT4) and reducing oxidative stress in aged male rats when compared to adults. Tahiliani and Kar<sup>39</sup> revealed that MO leaf extract has therapeutic efficacy in managing hyperthyroidism, an autoimmune condition, by suppressing T3 production and release.

Our results showed that MOS treatment led to improvements in AST and ALT levels, suggesting a hepatoprotective effect. A modest dose of M. seeds (500 mg/kg B.W.) was more effective at lowering ALT, although larger doses (1000 & 2000 mg/kg B.W.) produced the lowest level when compared to the control group<sup>20</sup>.

This study concluded that MOS treatment led to improvements in urea and creatinine levels, suggesting a renal protective effect. MO reduces inflammation and

Compound	Area (Sample)	Concentration S (ng/g)	Concentration S (mg/g)
ASP	1426.98	10711189.79	10.71
GLU	6742.52	60270978.95	60.27
Serine	1632.96	8117751.79	8.12
Histidine	441.34	5915776.01	5.92
Glycine	3518.41	12872315.78	12.87
Threonine	1051.08	5883521.42	5.88
Arginine	5301.38	38192078.24	38.19
Alanine	2513.66	10227841.74	10.23
Tyrosine	461.20	3846887.14	3.85
Cystine	4.24064	597574.11	0.60
Valine	1817.97	9686963.72	9.69
Methionine	1072.21	5130091.14	5.13
Phenylalanine	1399.57	11036623.03	11.04
Isoleucine	1719.54	8218485.13	8.22
Leucine	2687.61	14500137.30	14.50
Lysine	221.63	3599818.29	3.60
Proline	454.56	10849480.01	10.85

Table 3: The amino acid content in moringa oleifera seed (MOS)



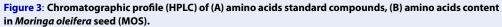

### Biomedical Research and Therapy 2024, 11(10):6813-6824

Table 4: ( $\overline{X} \pm$  SE) and Tukey test of serum liver functions, kidney function, thyroid hormones and free testosterone

Parameters	Groups						
	G1: Adult control (N = 5)	G2: Adult+MOS (N = 5)	G3: Old control (N = 5)	G4: Old+MOS (N = 5)			
AST (U/L)	$75.6\pm1.02$	$\textbf{72.8} \pm \textbf{1.01}$	$87.8 \pm 2.8$	$78.2\pm8.3$			
Tukey test	a	a	а	a			
ALT (U/L)	$25.2\pm2.05$	$20.0\pm0.54$	$40.4\pm5.19$	34.0±2.5			
Tukey test	ab	a	с	bc			
Albumin (g/dL)	$3.0\pm0.25$	$3.86\pm0.13$	$2.54\pm0.17$	3.68±0. 20			
Tukey test	ab	с	a	bc			
Total protein (g/dL)	$5.98\pm0.18$	6.50±0.266	4.72±0.33	6.90±0.25			
Tukey test			a				
Urea (mg/dL)	$54.8\pm2.13$	46.5±1.6	60.2±1.8	48.96±1.92			
Tukey test	bc	a	с	ab			
Creatinine (mg/dL)	$0.46\pm0.02$	$0.34{\pm}0.02$	$0.74{\pm}0.05$	$0.50{\pm}0.044$			
Tukey test	ab	a	с				
Free T3 (pg/mL)	$5.62\pm0.36$	8.07±0.7	3.66±0.1	6.38±0.47			
Tukey test		с	a	bc			
Free T4 (ng/dl)	$2.10\pm0.02$	3.6±0.31	2.0±0.03	3.1±0.2			
Tukey test	a		ab				
Free testosterone (pg/ml)	$14.3\pm0.6$	19.6±1.2	13.2±0.6	18.7±0.7			
Tukey test		a	а	ab			

Data expressed as mean  $\pm$  SE, n = 5. Values with the same superscript in the raw are not statistically different. The groups are statistically significant (P < 0.05) as compared with control; using one-way ANOVA followed by Tukey's HSD multiple comparisons as a post-hoc test.

oxidative stress, which are common causes of kidney disease <sup>40</sup>.

### CONCLUSIONS

From the current study, it is clear that MOS can increase sexual behavior in male rats and could potentially have an impact depending on particular circumstances. MOS exhibited a significant decrease in the MDA level and an increase in GST and AChE activities in brain tissue. Additionally, MOS improves the role of the thyroid by raising the thyroid hormones FT3 and FT4. These findings highlight the crucial role of wild MOS bioactive components in brain, thyroid, and testicular function. Further study in this area may uncover the underlying mechanisms, paving the way for the development of new treatments for age-related issues.

### **ABBREVIATIONS**

ABTS: 2,2'-azino-bis (3-ethylbenzothiazoline-6-sulfonic acid), AChE: Acetylcholinesterase, ALT: Alanine aminotransferase, AST: Aspartate aminotransferase, DPPH: 2,2-diphenyl-1-picrylhydrazyl-hydrate, EAEA: Egyptian Atomic Energy Authority, FT3: Free triiodothyronine, FT4: Free thyroxine, GST: Glutathione S-transferase, HPG Axis: Hypothalamic-pituitary-gonadotropic axis, HPLC: High-Performance Liquid Chromatography, LH: Luteinizing hormone, LPO: Lipid peroxidation, MDA: Malondialdehyde, MO: Moringa oleifera, MOS: Moringa oleifera seeds, ROS: Reactive oxygen species

### ACKNOWLEDGMENTS

The authors wish to extend their heartfelt appreciation to Prof. Dr. Adel Bakeer, an esteemed Professor of

Table 5: ( $\overline{X} \pm$ SE) and Tukey test	of tissues antioxidant enz	ymes and lipid peroxidation
--	----------------------------	-----------------------------

	Testicular			Brain		
Oxidative marker Groups	GST (nmol/min/ mg protein)	AChE (μmol/min/ μg protein)	MDA (nmol/mg protein)	GST (nmol/ min/mg protein)	AChE (μmol/min/μg protein)	MDA (nmol/mg protein)
G1: Adult con- trol	$176.4 \pm 2.83$	$4.98\pm0.31$	$158.6 \pm 2.2$	$235\pm8.94$	$5.92\pm0.24$	$149.4\pm1.63$
Tukey test						
<b>G2</b> : Adult+MOS	$251.2\pm5.49$	$9.24\pm0.12$	$147 \pm 1.87$	$336\pm9.28$	$10.82\pm0.32$	$134\pm1.78$
Tukey test	d	d	a	с	d	а
G3: Old control	$97.0 \pm 4.63$	$2.96 \pm 0.166$	$209.4\pm2.8$	$100\pm20.7$	$4.12\pm0.21$	$187.4 \pm 1.63$
Tukey test	a	a	d	а	а	d
G4: Old+MOS	$215.8 \pm 3.89$	$\textbf{6.84} \pm \textbf{0.172}$	$183.8\pm2.3$	$\textbf{288.2} \pm \textbf{4.8}$	$\textbf{7.88} \pm \textbf{0.32}$	$170.2\pm2.57$
Tukey test	с	с	с	с	с	с

Data expressed as mean ± SE, n = 5. Values with the same superscript in the column are not statistically different. The groups are statistically significant (P < 0.05) as compared with control; using one-way ANOVA

followed by Tukey's HSD multiple comparisons as a post-hoc test.

### Table 6: Histopathological alterations severity in the testes and brain

Organ	Histopathological alterations	G1: Adult control	G2: Adult+MOS	G3: Old control	G4: Old+MOS
Testes	Degenerated seminiferous tubules	+	-	+++	-
Brain	nuclear pyknosis and neuronal degeneration	+	-	+	-

+++ sever, ++ moderate, + mild, - nill

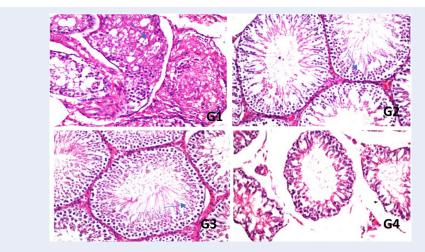

Figure 4: Histopathological findings in testicular tissue. G1: Adult rat testes showed degenerated seminiferous tubules with clotting of luminal spermatogonial contents. G2: old rats testes showed Shrinking and atrophy with irregular outline seminiferous tubules with lose of spermatogenic series. G3: Adult rats administered MOS showed normal histological structure of seminiferous tubules with couplet spermatogenic series in the lumen. G4: old rat administered MOS showed no histopathological alteration.

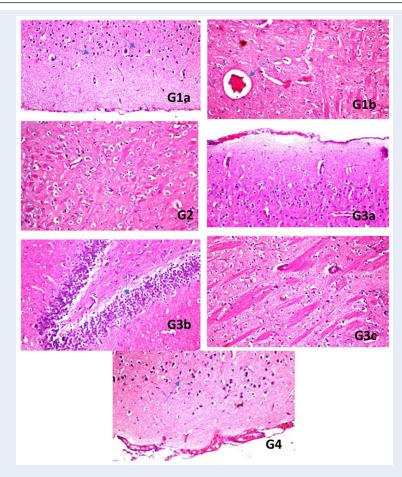

Figure 5: Histopathological findings in brain. G1a: cerebral cortex showing nuclear pyknosis and degeneration of the neurons. G1b: striatum showing congestion in blood vessels. G2: striatum showing intra cellular oedema of the neurons. G3a: cerebral cortex showing nuclear pyknosis and degeneration were noticed in some neurons. G3b: fascia dentate and hilus showing nuclear pyknosis and degeneration were observed in some neurons. G3c: striatum showing intracellular oedema in the neurons. G4: Cerebral cortex, congestion was observed in the meningeal blood vessels associated with nuclear pyknosis and degeneration of the neurons.

Pathology at the Faculty of Veterinary Medicine, University of Cairo, for his invaluable support throughout the histopathological examination.

### **AUTHOR'S CONTRIBUTIONS**

Noha Sayed Hamed: Writing – review & editing, Writing – original draft, Visualization, Validation, Methodology, Formal analysis, Data curation, conducted the experiments, Conceptualization. Hoda Badr Hammad: Editing, Validation, Data curation. Mona Ibrahim Abdou: Writing – review & editing, Formal analysis, Data curation, Conceptualization. All authors read and approved the final manuscript.

### **FUNDING**

None.

### AVAILABILITY OF DATA AND MATERIALS

Data and materials used and/or analyzed during the current study are available from the corresponding author on reasonable request.

### **ETHICS APPROVAL**

Ethical approval was sought and obtained from the Ethical Committee at the National Center for Radiation Research and Technology, EAEA (NCRRT-EAEA-12A/20).

### **CONSENT FOR PUBLICATION**

Not applicable.

### **COMPETING INTERESTS**

The authors declare that they have no competing interests.

### REFERENCES

- Leal SL, Yassa MA. Neurocognitive aging and the hippocampus across species. Trends in Neurosciences. 2015;38(12):800– 12. PMID: 26607684. Available from: https://doi.org/10.1016/j. tins.2015.10.003.
- Glisky EL. Changes in Cognitive Function in Human Aging. In: Riddle DR, editor. Brain Aging: Models, Methods, and Mechanisms. Boca Raton (FL): CRC Press/Taylor & Francis, Chapter 1(2007). https://www.ncbi.nlm.nih.gov/books/NBK3885/. 2007;.
- Khandwala YS, Baker VL, Shaw GM, Stevenson DK, Lu Y, Eisenberg ML. Association of paternal age with perinatal outcomes between 2007 and 2016 in the United States: population based cohort study. BMJ (Clinical Research Ed). 2018;363:k4372. PMID: 30381468. Available from: https://doi.org/10.1136/bmj.k4372.
- Santiago J, Silva JV, Alves MG, Oliveira PF, Fardilha M. Testicular aging: an overview of ultrastructural, cellular, and molecular alterations. The Journals of Gerontology Series A, Biological Sciences and Medical Sciences. 2019;74(6):860–71. PMID: 29688289. Available from: https://doi.org/10.1093/gerona/ gly082.
- Hajam YA, Rani R, Ganie SY, Sheikh TA, Javaid D, Qadri SS. Oxidative Stress in Human Pathology and Aging: Molecular Mechanisms and Perspectives. Cells. 2022;11(3):552. PMID: 35159361. Available from: https://doi.org/10.3390/ cells11030552.
- Liao M, Sun C, Li R, Li W, Ge Z, Adu-Frimpong M, et al. Amelioration action of gastrodigenin rhamno-pyranoside from Moringa seeds on non-alcoholic fatty liver disease. Food Chemistry. 2022;379:132087. Available from: https://doi.org/ 10.1016/j.foodchem.2022.132087.
- Maryann CU, Lord A, Uchechukwu N, Chibuike CU. Potential of Moringa oleifera seeds and leaves as functional food ingredients for human health promotion. Journal of Food and Nutrition Research. 2018;57(1):1–14.
- Görgüç A, Gençdağ E, YFM. Bioactive peptides derived from plant origin by-products: biological activities and technofunctional utilizations in food developments - A review. Food Research International. 2020;136:109504. PMID: 32846583. Available from: https://doi.org/10.1016/j.foodres.2020.109504.
- Jain A, Subramanian R, Manohar B, Radha C. Preparation, characterization and functional properties of Moringa oleifera seed protein isolate. Journal of Food Science and Technology. 2019;56(4):2093–104. PMID: 30996443. Available from: https://doi.org/10.1007/s13197-019-03690-0.
- Owon M, Osman M, Ibrahim A, Salama MA, Matthäus B. Characterisation of different parts from Moringa oleifera regarding protein, lipid composition and extractable phenolic compounds. Oilseeds and Fats, Crops and Lipids. 2021;28:45. Available from: https://doi.org/10.1051/ocl/2021035.
- Gu X, Yang Y, Wang Z. Nutritional, phytochemical, antioxidant, α-glucosidase and α-amylase inhibitory properties of Moringa oleifera seeds. South African Journal of Botany. 2020;133:151–60. Available from: https://doi.org/10.1016/j. sajb.2020.07.021.
- Ziani BE, Rached W, Bachari K, Alves MJ, Calhelha RC, Barros L. Detailed chemical composition and functional properties of Ammodaucus leucotrichus Cross. & amp; Dur. and Moringa oleifera Lamarck. Journal of Functional Foods. 2019;53:237– 47. Available from: https://doi.org/10.1016/j.jff.2018.12.023.
- Mehwish HM, Rajoka MS, Xiong Y, Cai H, Aadil RM, Mahmood Q, et al. Green synthesis of a silver nanoparticle using Moringa oleifera seed and its applications for antimicrobial and sunlight mediated photocatalytic water detoxification. Journal

of Environmental Chemical Engineering. 2021;9(4):105290. Available from: https://doi.org/10.1016/j.jece.2021.105290.

- Xiong Y, Rajoka MS, Mehwish HM, Zhang M, Liang N, Li C, et al. Virucidal activity of Moringa A from Moringa oleifera seeds against Influenza A Viruses by regulating TFEB. International Immunopharmacology. 2021;95:107561. PMID: 33744778. Available from: https://doi.org/10.1016/j.intimp.2021.107561.
- Liang LL, Cai SY, Gao M, Chu XM, Pan XY, Gong KK. Purification of antioxidant peptides of Moringa oleifera seeds and their protective effects on H2O2 oxidative damaged Chang liver cells. Journal of Functional Foods. 2020;64:64. Available from: https://doi.org/10.1016/j.jff.2019.103698.
- Olusola AO, Ekun EO. Moringa oleifera seed protein hydrolysates inhibit haemoglobin glycosylation and αglucosidase activity in-vitro. Global Journal of Medical Research. 2019;19:3–8.
- Abou-Hashem MM, Abo-Elmatty DM, Mesbah NM, El-Mawgoud AMA. Induction of sub-G0 arrest and apoptosis by seed extract of Moringa peregrina (Forssk.) Fiori in cervical and prostate cancer cell lines. Journal of Integrative Medicine. 2019;17(6):410–22. PMID: 31669164. Available from: https://doi.org/10.1016/j.joim.2019.09.004.
- Aderinola TA, Fagbemi TN, Enujiugha VN, Alashi AM, Aluko RE. Amino acid composition and antioxidant properties of Moringa oleifera seed protein isolate and enzymatic hydrolysates. Heliyon. 2018;4(10):e00877. PMID: 30386828. Available from: https://doi.org/10.1016/j.heliyon.2018.e00877.
- Hwang ES, Thi ND. Effects of Extraction and Processing Methods on Antioxidant Compound Contents and Radical Scavenging Activities of Laver (Porphyra tenera). Preventive Nutrition and Food Science. 2014;19(1):40–8. PMID: 24772408. Available from: https://doi.org/10.3746/pnf.2014.19.1.040.
- El-Hak HN, Moustafa AR, Mansour SR. Toxic effect of Moringa peregrina seeds on histological and biochemical analyses of adult male Albino rats. Toxicology Reports. 2017;5:38–45. PMID: 29276689. Available from: https://doi.org/10.1016/j. toxrep.2017.12.012.
- Ellman GL, Courtney KD, Andres V, Feather-Stone RM. A new and rapid colorimetric determination of acetylcholinesterase activity. Biochemical Pharmacology. 1961;7(2):88–95. PMID: 13726518. Available from: https://doi.org/10.1016/0006-2952(61)90145-9.
- Habig WH, Pabst MJ, Jakoby WB. Glutathione S-transferases. The first enzymatic step in mercapturic acid formation. The Journal of Biological Chemistry. 1974;249(22):7130–9. PMID: 4436300. Available from: https://doi.org/10.1016/S0021-9258(19)42083-8.
- Ohkawa H, Ohishi N, Yagi K. Assay for lipid peroxides in animal tissues by thiobarbituric acid reaction. Analytical Biochemistry. 1979;95(2):351–8. PMID: 36810. Available from: https://doi.org/10.1016/0003-2697(79)90738-3.
- Banchroft JD, Stevens A, Turner DR. Theory and practice of histological techniques. Fourth Ed. Churchil Livingstone, New York, London, San Francisco, Tokyo (1996).;.
- Ismail Z, Ahmad WI, Hamjah SH, Astina IK. The Impact of Population Ageing: A Review. Iranian Journal of Public Health. 2021;50(12):2451–60. PMID: 36317043. Available from: https: //doi.org/10.18502/ijph.v50i12.7927.
- Manisha N, Rajak R, Jat D. Oxidative stress and antioxidants: an overview. International Journal of Advanced Research and Review. 2017;2:110–9.
- Mohlala K, Offor U, Monageng E, Takalani NB, Opuwari CS. Overview of the Effects of Moringa oleifera Leaf Extract on Oxidative Stress and Male Infertility: A Review. Applied Sciences (Basel, Switzerland). 2023;13(7):4387. Available from: https://doi.org/10.3390/app13074387.
- Spiers JG, Chen HJ, Sernia C, Lavidis NA. Activation of the hypothalamic-pituitary-adrenal stress axis induces cellular oxidative stress. Frontiers in Neuroscience. 2015;8:456. PMID: 25646076. Available from: https://doi.org/10.3389/fnins.2014. 00456.

- Greifová H, Jambor T, Tokárová K, Speváková I, Kniá N, LukáN. Resveratrol attenuates hydrogen peroxide-induced oxidative stress in TM3 Leydig cells in vitro. Journal of Environmental Science and Health Part A, Toxic/Hazardous Substances {&}amp; Environmental Engineering. 2020;55(5):585–95. PMID: 32178576. Available from: https://doi.org/10.1080/ 10934529.2020.1717899.
- Darbandi M, Darbandi S, Agarwal A, Sengupta P, Durairajanayagam D, Henkel R. Reactive oxygen species and male reproductive hormones. Reproductive Biology and Endocrinology. 2018;16(1):87. PMID: 30205828. Available from: https: //doi.org/10.1186/s12958-018-0406-2.
- Asadi N, Bahmani M, Kheradmand A, Rafieian-Kopaei M. The Impact of Oxidative Stress on Testicular Function and the Role of Antioxidants in Improving it: A Review. Journal of Clinical and Diagnostic Research : JCDR. 2017;11(5):01– 05. PMID: 28658802. Available from: https://doi.org/10.7860/ JCDR/2017/23927.9886.
- Prabsattroo T, Wattanathorn J, lamsaard S, Somsapt P, Sritragool O, Thukhummee W. Moringa oleifera extract enhances sexual performance in stressed rats. Journal of Zhejiang University Science B. 2015;16(3):179–90. PMID: 25743119. Available from: https://doi.org/10.1631/jzus.B1400197.
- Zade SV, Dabhadkar KD, Thakare GV, Pare RS. Effect of Aqueous Extract of Moringa oleifera Seed on Sexual Activity of Male Albino Rats. Biological Forum : An International Journal. 2013;5(1):129–40.
- Syarifuddin N, Toleng A, Rahardja D, Ismartoyo I, Yusuf M. Improving Libido and Sperm Quality of Bali Bulls by Supplementation of Moringa oleifera Leaves. Media Peternakan. 2017;40(2):88–93. Available from: https://doi.org/10.5398/

medpet.2017.40.2.88.

- Widiastini LP, Karuniadi IG, Tangkas M. Ethanol Extract of Moringa oleifera Increased the Number of Spermatozoa and Improved Sperm Morphology of Old Rattus norvegicus. Jurnal Bioteknologi & Biosains Indonesia. 2022;9:11–9.
- Mohamed MA, Ahmed MA, Sayed RAE. Molecular effects of Moringa leaf extract on insulin resistance and reproductive function in hyperinsulinemic male rats. Journal of Diabetes and Metabolic Disorders. 2019;18(2):487–94. PMID: 31890674. Available from: https://doi.org/10.1007/s40200-019-00454-7.
- Azlan UK, Annuar NAK, Mediani A, Aizat WM, Damanhuri HA, Tong X, et al. An insight into the neuroprotective and anti-neuroinflammatory effects and mechanisms of Moringa oleifera. Frontiers in Pharmacology. 2023;13:1035220. PMID: 36686668. Available from: https://doi.org/10.3389/fphar.2022. 1035220.
- Sikora E, Bielak-Zmijewska A, Dudkowska M, Krzystyniak A, Mosieniak G, Wesierska M, et al. Cellular Senescence in Brain Aging. Frontiers in Aging Neuroscience. 2021;13:646924.
  PMID: 33732142. Available from: https://doi.org/10.3389/ fnagi.2021.646924.
- Tahiliani P, Kar A. Role of Moringa oleifera leaf extract in the regulation of thyroid hormone status in adult male and female rats. Pharmacological Research. 2000;41(3):319–23. PMID: 10675284. Available from: https://doi.org/10.1006/phrs.1999. 0587.
- Akter T, Rahman MA, Moni A, Apu MA, Fariha A, Hannan MA. Prospects for Protective Potential of Moringa oleifera against Kidney Diseases. Plants. 2021;10(12):2818. PMID: 34961289. Available from: https://doi.org/10.3390/plants10122818.