Open Access Full Text Article

Treatment of arteriovenous malformations associated with ruptured intracranial aneurysm

Le Minh Thang¹, Tran Chi Cuong¹, Nguyen-Dao Nhat Huy¹, Nguyen Luu Giang¹, Nguyen Quang Hung², Nguyen Hai Dang², Ton Nu Thi Diem², Nguyen Trung Tinh², Nguyen Minh Duc^{3,*®}



Use your smartphone to scan this QR code and download this article

ABSTRACT

Spontaneous subarachnoid hemorrhage (SAH) is a specific characteristic of aneurysmal rupture. SAH coexisting with arteriovenous malformations is challenging to treat because the patient status at admission is severe and the therapeutic approach is multidisciplinary: endovascular treatment, cerebral fluid drainage, and decompressive craniectomy. We report a clinical case successfully treated for cerebellar hemorrhage due to a ruptured aneurysm with arteriovenous malformations. A 65-year-old woman was admitted to Can Tho SIS General Hospital within six hours of stroke onset. She experienced loss of consciousness, aphasia, and high blood pressure. Non-contrast computed tomography showed a diffused SAH in both cerebellum hemispheres, Sylvian fissure, intraventricular hemorrhage, and non-communicating hydrocephalus. Her medical history included uncontrolled hypertension. The patient underwent multidisciplinary treatment for hydrocephalus, cerebellar edema, and embolization to control recurrent ruptured arteriovenous malformations. She recovered well and was discharged on day 30 with a Modified Rankin Scale score of 1.

¹Digital subtraction angiography Unit, Can Tho S.I.S General Hospital, Can Tho, Viet Nam

²Department of Surgery, Can Tho S.I.S General Hospital, Can Tho, Viet Nam

³Department of Radiology, Pham Ngoc Thach University of Medicine, Ho Chi Minh City, Viet Nam

Correspondence

Nguyen Minh Duc, Department of Radiology, Pham Ngoc Thach University of Medicine, Ho Chi Minh City, Viet Nam

Email: bsnguyenminhduc@pnt.edu.vn

History

- Received: Mar 18, 2023
- Accepted: Apr 23, 2023
- Published: Apr 30, 2023

DOI : 10.15419/bmrat.v10i4.801

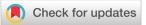

Copyright

© Biomedpress. This is an openaccess article distributed under the terms of the Creative Commons Attribution 4.0 International license.



INTRODUCTION

The two common treatment options for spontaneous subarachnoid hemorrhage (SAH) due to aneurysmal rupture are surgical clipping and endovascular treatment^{1,2}. In addition, external ventricular drains are placed early to control hydrocephalus, and elevated intracranial pressure is present after SAH. While magnetic resonance (MRA) or computed tomography angiography (CTA) can identify the ruptured aneurysm, digital subtraction angiography (DSA) is the gold standard for exactly detecting these aneurysms and other specific lesions³. During craniectomy, intracranial arteriovenous malformations (AVMs) related to these ruptured aneurysms sometimes appear in the same operative field³. The order of therapeutic options based on the clinical condition at admission is thus essential for deciding successful treatment strategies. AVMs and feeder artery aneurysms have a stronger relationship in infra-tentorial than supratentorial regions⁴. The incidence of AVMs with intracranial aneurysms is more frequent than each lesion alone. In these cases, endovascular embolization is the optimal treatment option, with or without neurosurgery^{1,3}. We report a clinical case with an AVM-associated ruptured intracranial aneurysm successfully treated with surgery at the acute stage and endovascular embolization at the stable stage.

CASE REPORT

Patient information

A 65-year-old woman was admitted to Can Tho SIS General Hospital after a sudden onset of headache, vomiting, and impaired consciousness six hours before. Uncontrolled hypertension was noted within the last five years.

Clinical findings

On examination, the patient's blood pressure was 140/70 mmHg, with a heart rate of 94 bpm, oxygen saturation of 93% on room air, respiratory rate of 20 times/min, and blood glucose of 190 mg/dL. Her Glasgow Coma Scale (GCS) score was 10 (E2V3M5) with a stiff neck.

Diagnostic assessment

Non-contrast computed tomography (NCCT) showed a diffused SAH in both cerebellum hemispheres, Sylvian fissure, intraventricular hemorrhage, and non-communicating hydrocephalus due to cerebellar edema. This uncommon SAH type might not have a typical hypertensive cause. The CTA suggested AVMs where the feeder artery arose from the right posterior inferior cerebellar artery (PICA) and drained into the sinuses' confluence (**Figure 1**).

Cite this article : Thang L M, Cuong T C, Huy N N, Giang N L, Hung N Q, Dang N H, Diem T N T, Tinh N T, Duc N M. **Treatment of arteriovenous malformations associated with ruptured intracranial aneurysm** . *Biomed. Res. Ther.* 2023; 10(4):5614-5618.

Treatment

The loss of consciousness was mostly due to hydrocephalus. A ventriculoperitoneal (VP) shunt was first placed to drain cerebrospinal fluid and relieve intracranial hypertension.

Two days after shunting, the patient could open her eyes and respond to simple commands. Three days later, she had a decreased GCS and developed respiratory distress. An immediate NCCT showed that progressive cerebellar edema compressed the brainstem. Therefore, a decompressive craniectomy was performed (**Figure 2**). Using the midline suboccipital approach, we followed the PICA to the superior part of the cerebellum, where we found a bleeding PICA aneurysm. The aneurysm was clipped with a 7-mm strong curved clip (Aesculap) to stop the bleeding before the surgery finished.

The postoperative NCCT showed no new hemorrhage and reduced compression to the brainstem. Twelve days after surgery, the patient had completely recovered. A DSA then showed small cerebellar AVMs, including branches of the right PICA draining directly into the sinuses' confluence (Spetzler-Martin Grade III). The right vertebral artery was accessed via a co-axial system with a Chaperon 6F guiding catheter (Microvention) and 0.035" wire (Terumo), making a roadmap. A Magic 1.2F microcatheter (Balt) and Hybrid 0.007" microwire (Balt) then approached selectively into the right PICA, followed by one embolization with a solution comprising 1 mL glue Histoacryl (B.Braun) diluted in 1.5 mL Lipiodol Ultra-Fluid (Guerbet) at a 2:3 ratio to provide a moderate concentration (40%). Angiography showed that the AVMs were almost completely occluded (Figure 3). After 30 days of treatment, the patient's Modified Rankin Scale score was 1.

DISCUSSION

Among intracranial aneurysms, 10–20% are associated with AVMs, and even up to 58%^{3,5,6}. In addition, the intracranial hemorrhage risk in patients with coexisting unruptured AVMs and aneurysms was 7% per year compared with 3% in those with isolated AVMs⁷. The size and location of intracranial aneurysms can predict their annual rupture risk and five-year cumulative rupture rate. Yu *et al.* used a simplified four-type classification for AVMs associated with aneurysms². Infratentorial AVMs are more often associated with intracranial aneurysms, hemorrhagic presentation, and unfavorable outcomes than are supratentorial AVMs^{1,8}. The PICA has six segments and two loops: the basilar artery to vertebral artery to PICA junction, the anterior medullary segment, the lateral medullary segment, the tonsillomedullary segment, the telovelotonsillar segment, and the cortical segment. One study reported no aneurysms in the cortical segment among 20 patients with PICA aneurysms. In our case, the ruptured saccular aneurysm originating from the feeding (PICA) artery of the AVM (type II) was in the cortical segment. A midline suboccipital craniotomy was a suitable approach to this aneurysm⁹. Treatment decisions must carefully consider the clinical presentation and anatomic relationship of the intracranial aneurysm to the AVM nidus¹⁰. The intraventricular hemorrhage, SAH, and non-communicating hydrocephalus caused this patient's impaired consciousness, severe thunderclap headache, and neck stiffness at admission. The decompressive craniectomy, clipping, and VP shunt were prioritized over endovascular therapy. After controlling the source of hemorrhage and patient recovery, the AVM was treated by embolization to prevent recurrent hemorrhage.

In low-grade (Spetzler–Martin grades I and II) AVMs treated with a Gamma Knife, the presence of an associated aneurysm was not related to bleeding after radiosurgery. This Spetzler–Martin grade III AVM was considered a high-grade AVM at high risk of recurrent hemorrhage or death and recommended for multimodality treatment¹¹. However, the AVM was occluded completely after emergency surgery and embolization during hospitalization. After one year, the patient will be rechecked for AVMs by magnetic resonance imaging and MRA.

CONCLUSIONS

We described a case with a ruptured PICA aneurysm associated with AVM that was totally treated, despite a coma. Before the interventional treatment of AVMs, recognition of the associated anatomic abnormalities is essential to develop the treatment strategy, especially with respect to resolving both the consequences of and reasons for this complicated disease. After the recovery stage, embolization played an essential role in preventing the growth and recurrent rupture of AVMs. The combined multidisciplinary treatment is considered effective to improve patient outcomes.

ABBREVIATIONS

AVMs: Arteriovenous malformations, **CTA**: Computed tomography angiography, **DAS**: Digital subtraction angiography, **SAH**: Subarachnoid hemorrhage

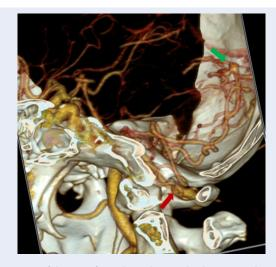

Figure 1: Lesions in CTA: origin of the PICA from the right vertebral artery (red arrow), with an aneurysm in the PICA (green arrow).

Abbreviations: CTA: Computed tomography angiography; PICA: posterior inferior cerebellar artery

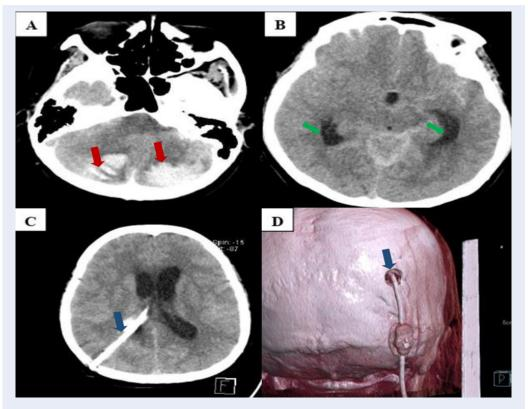

Figure 2: The order of neurosurgery approaches to improve patient outcome in the acute stage. (A) Intracranial hemorrhage in both cerebellum hemispheres (red arrow). (B) SAH in the Sylvian fissure and noncommunicated hydrocephalus (green arrow). (C, D) The VP shunt approached from the right side of Keen's point (blue arrow).

Abbreviations: SAH: Subarachnoid hemorrhage; VP: ventriculoperitoneal

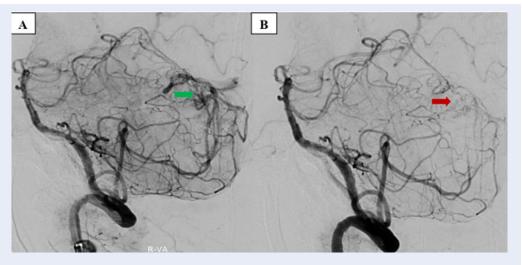

Figure 3: Embolization procedure in the stable stage. (A) AVM before embolization (green arrow). (B) AVM occluded after embolization (red arrow). Abbreviations: AVM: Arteriovenous malformation

ACKNOWLEDGMENTS

None.

AUTHOR'S CONTRIBUTIONS

Le Minh Thang and Tran Chi Cuong contributed equally to this article as co-first authors. Le Minh Thang, Nguyen Hai Dang, and Nguyen Minh Duc contributed to write original draft. Tran Chi Cuong, Nguyen Dao Nhat Huy, and Le Minh Thang contributed to undergo interventional procedure, collect, and interpret the imaging. Nguyen Quang Hung and Nguyen Hai Dang contributed to perform VP shunt and aneurysm clipping before embolization. Le Minh Thang, Nguyen Hai Dang and Nguyen Minh Duc made substantial contributions to collect patient data and clinical data analysis. All authors have read, revised, and approved the final published version of the manuscript. All authors were responsible for submission of our study for publication.

FUNDING

None.

AVAILABILITY OF DATA AND MATERIALS

All data generated or analyzed during this study are included in this article and/or its online supplementary material files. Further enquiries can be directed to the corresponding author.

ETHICS APPROVAL AND CONSENT TO PARTICIPATE

Ethical approval was not necessary for the preparation of this article. Written informed consent was obtained

from the patient for publication of this case report and any accompanying images. Informed consent for patient information to be published in this article was obtained.

CONSENT FOR PUBLICATION

Written informed consent was obtained from the patient for publication of this case report and any accompanying images. A copy of the written consent is available for review by the Editor-in-Chief of this journal.

COMPETING INTERESTS

The authors declare that they have no competing interests.

REFERENCES

- da Costa L, Thines L, Dehdashti AR, Wallace MC, Willinsky RA, Tymianski M. Management and clinical outcome of posterior fossa arteriovenous malformations: report on a single-centre 15-year experience. Journal of Neurology, Neurosurgery, and Psychiatry. 2009;80(4):376–9. PMID: 19028763. Available from: 10.1136/jnnp.2008.152710.
- Yu JL, Yang S, Luo Q, Wang HL, Wang B, Qu YY. Endovascular treatment of intracranial ruptured aneurysms associated with arteriovenous malformations: a clinical analysis of 14 hemorrhagic cases. Interventional Neuroradiology. 2011;17(1):78–86. PMID: 21561563. Available from: 10.1177/ 159101991101700113.
- Redekop G, TerBrugge K, Montanera W, Willinsky R. Arterial aneurysms associated with cerebral arteriovenous malformations: classification, incidence, and risk of hemorrhage. Journal of Neurosurgery. 1998;89(4):539–46. PMID: 9761046. Available from: 10.3171/jns.1998;89.4.0539.

- Schmidt NO, Reitz M, Raimund F, Treszl A, Grzyska U, Westphal M. Clinical relevance of associated aneurysms with arteriovenous malformations of the posterior fossa. Acta Neurochirurgica Supplementum. 2011;112:131–5. PMID: 21692001. Available from: 10.1007/978-3-7091-0661-7_23.
- Lasjaunias P, Piske R, Terbrugge K, Willinsky R. Cerebral arteriovenous malformations (C. AVM) and associated arterial aneurysms (AA). Analysis of 101 C. AVM cases, with 37 AA in 23 patients. Acta Neurochirurgica. 1988;91(1-2):29–36. PMID: 3293363. Available from: 10.1007/BF01400524.
- Miyasaka K, Wolpert SM, Prager RJ. The association of cerebral aneurysms, infundibula, and intracranial arteriovenous malformations. Stroke. 1982;13(2):196–203. PMID: 7064191. Available from: 10.1161/01.str.13.2.196.
- Brown RD, Wiebers DO, Forbes GS. Unruptured intracranial aneurysms and arteriovenous malformations: frequency of intracranial hemorrhage and relationship of lesions. Journal of Neurosurgery. 1990;73(6):859–63. PMID: 2230969. Available from: 10.3171/jns.1990.73.6.0859.
- Abla AA, Nelson J, Rutledge WC, Young WL, Kim H, Lawton MT. The natural history of AVM hemorrhage in the posterior

fossa: comparison of hematoma volumes and neurological outcomes in patients with ruptured infra- and supratentorial AVMs. Neurosurgical Focus. 2014;37(3):6. PMID: 25175444. Available from: 10.3171/2014.7.FOCUS14211.

- Singh RK, Behari S, Kumar V, Jaiswal AK, Jain VK. Posterior inferior cerebellar artery aneurysms: anatomical variations and surgical strategies. Asian Journal of Neurosurgery. 2012;7(1):2–11. PMID: 22639684. Available from: 10.4103/1793-5482.95687.
- Shotar E, Sourour NA, Premat K, Haffaf I, Ghazanfari S, Jacquens A. Acute Subdural Hematomas in Ruptured Brain Arteriovenous Malformations: Association with Distal Flow-Related Aneurysms. Clinical Neuroradiology. 2020;30(2):305– 12. PMID: 30868256. Available from: 10.1007/s00062-019-00771-7.
- Stefani MA, Ribeiro DS, Mohr JP. Grades of brain arteriovenous malformations and risk of hemorrhage and death. Annals of Clinical and Translational Neurology. 2019;6(3):508–14. PMID: 30911574. Available from: 10.1002/acn3.723.